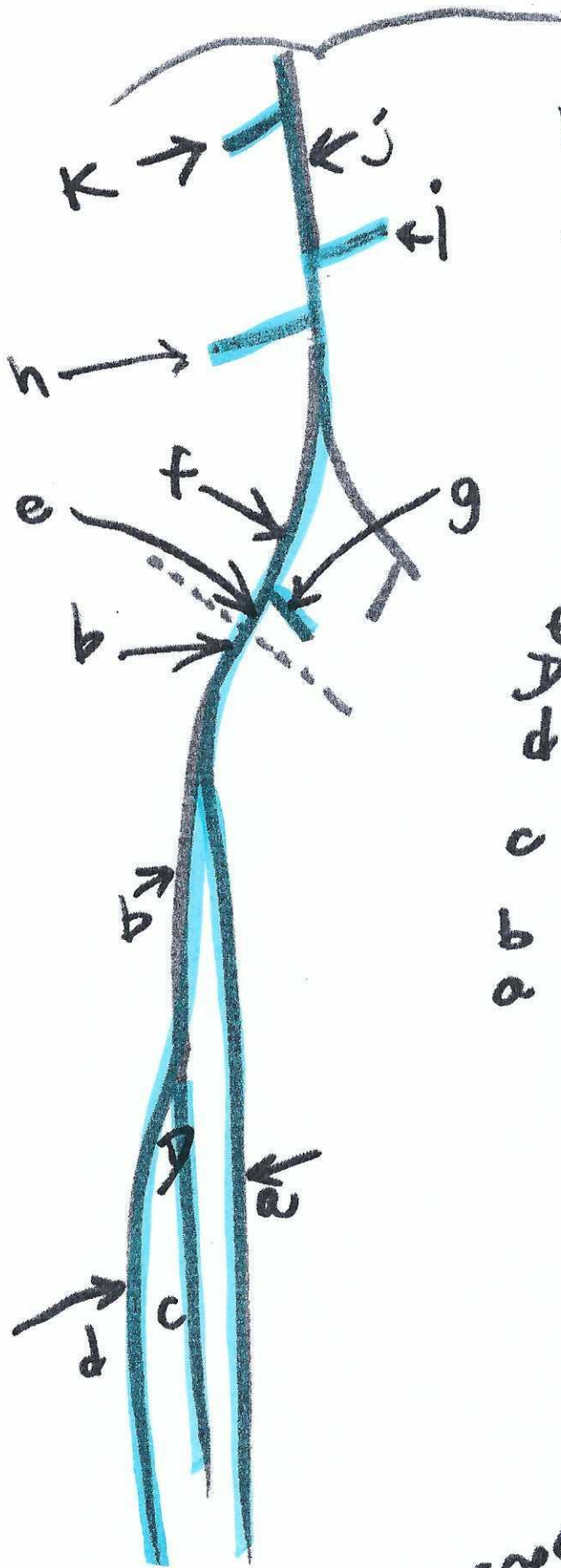




- k hepatic vein
- j IVC inferior vena cava
- i lt. renal v.
- h rt. renal v.
- g rt. internal iliac v.
- f Rt. common iliac v.
- e rt. external iliac v.
- d popliteal v.
- c small saphenous v.
- b post. tibial v.
- a femoral v.
- a great saphenous v.

some
veins
of right
lower
extremity
and
IVC

© barnes
2023

ddt